



ANATOMIC LANDMARKS OF THE MANDIBLE

By Sylvia I. Gines

Den1218/D230

THIS IS AN IMAGE OF INFERIOR
BORDER OF THE MANDIBLE



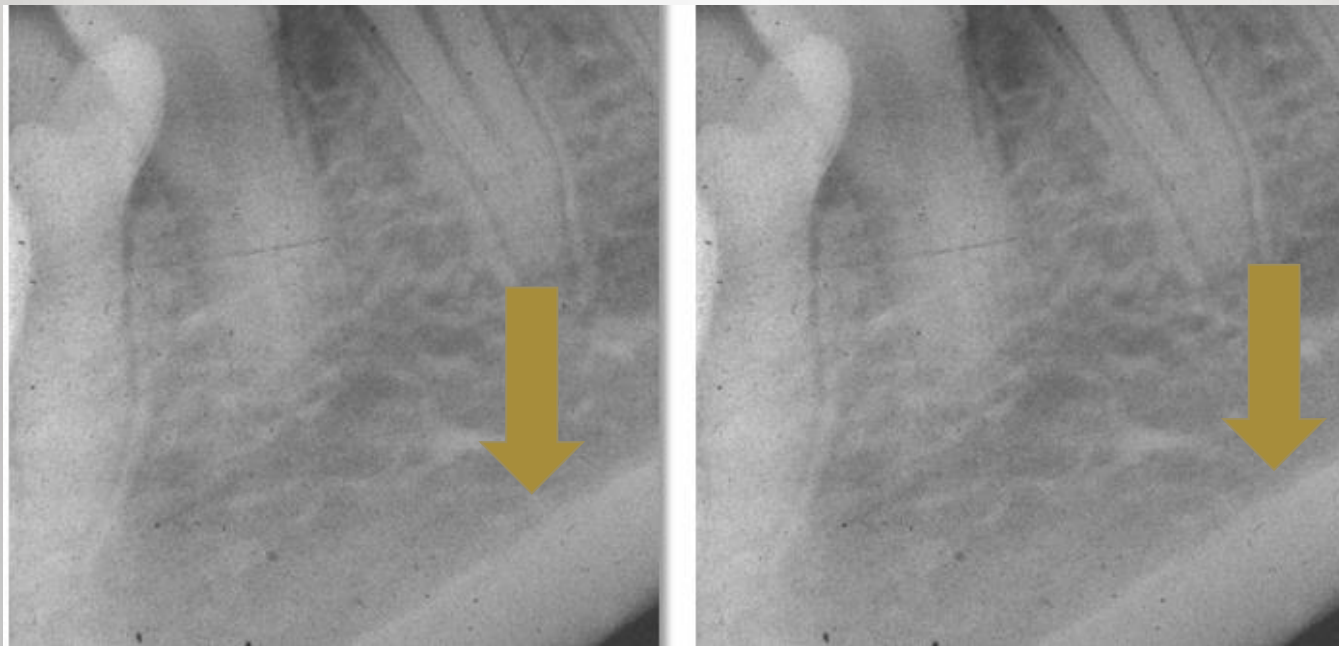

THIS IS AN IMAGE OF THE
MENTAL RIDGE



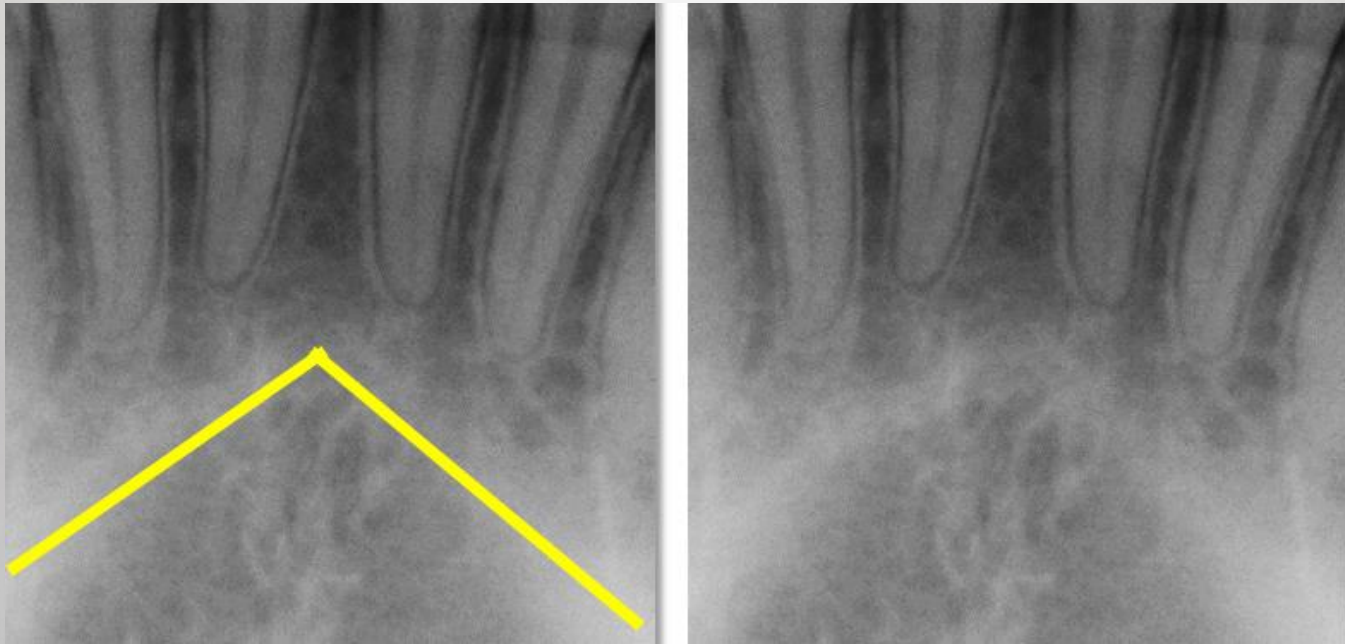

THIS IS AN IMAGE OF
NUTRIENT CANALS



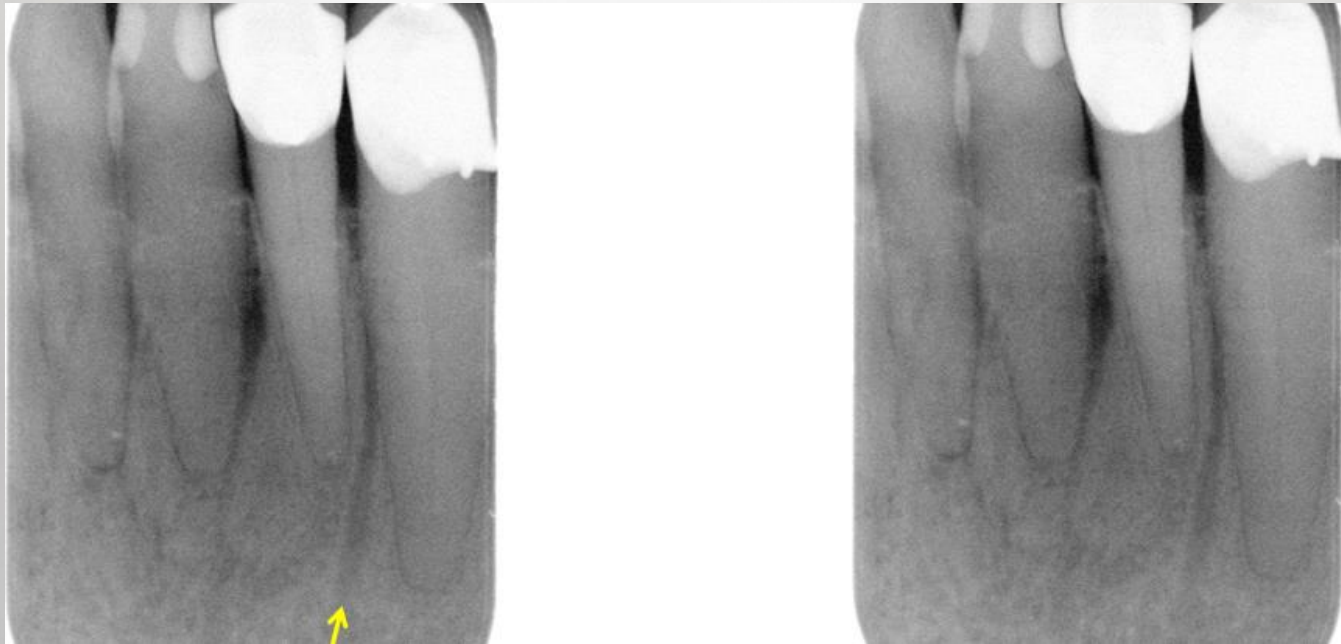

THIS IS AN IMAGE OF THE
LINGUAL FORAMEN



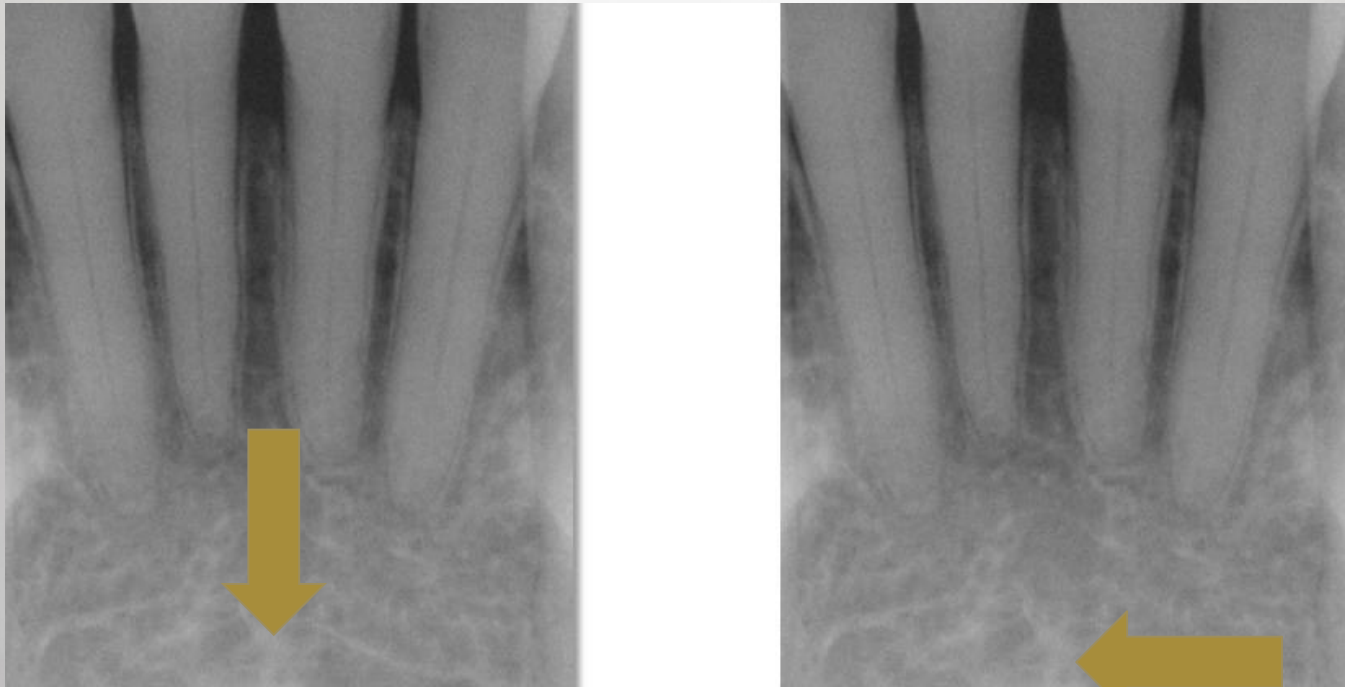

THIS IS AN IMAGE OF THE
MANDIBULAR RAMUS



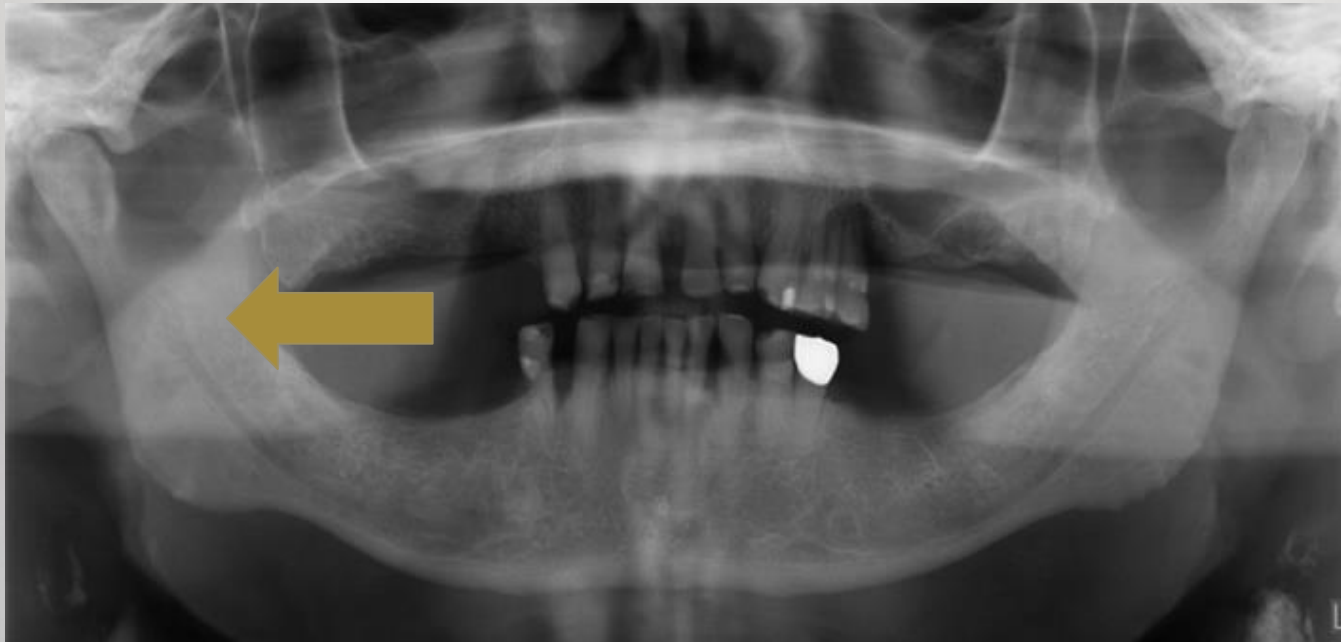

THIS IS AN IMAGE OF THE
MANDIBULAR CONDYLE

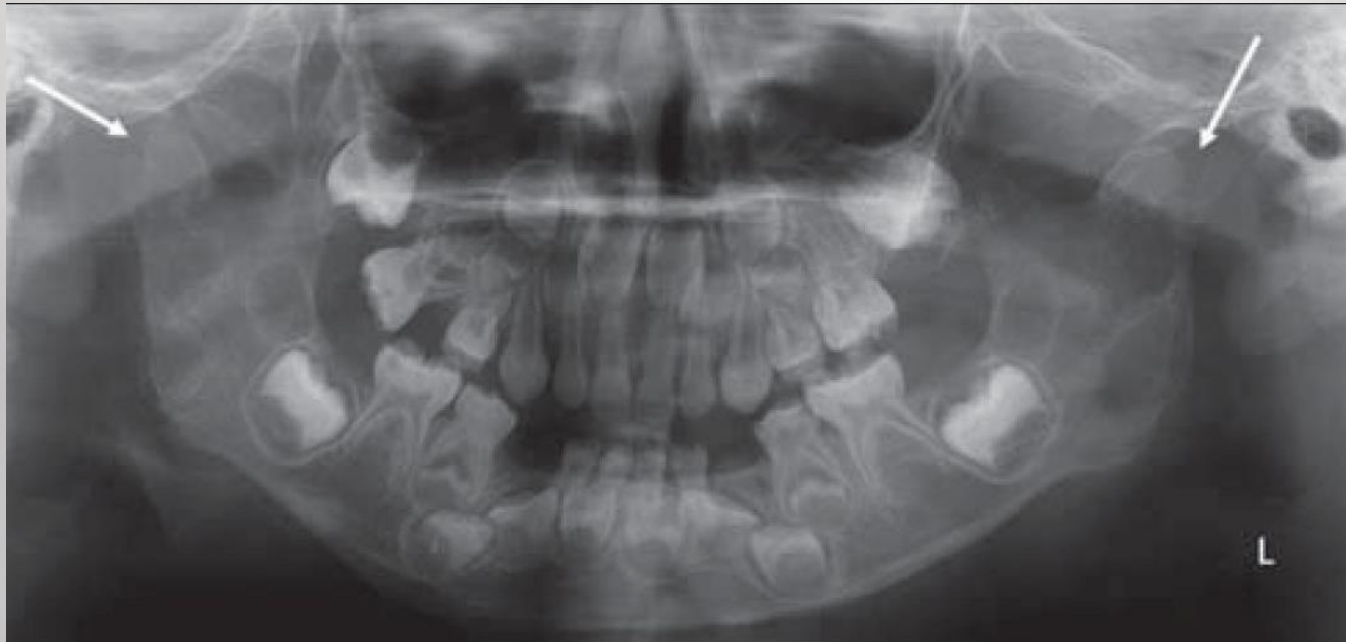

THIS IS AN IMAGE OF THE
CORONOID PROCESS

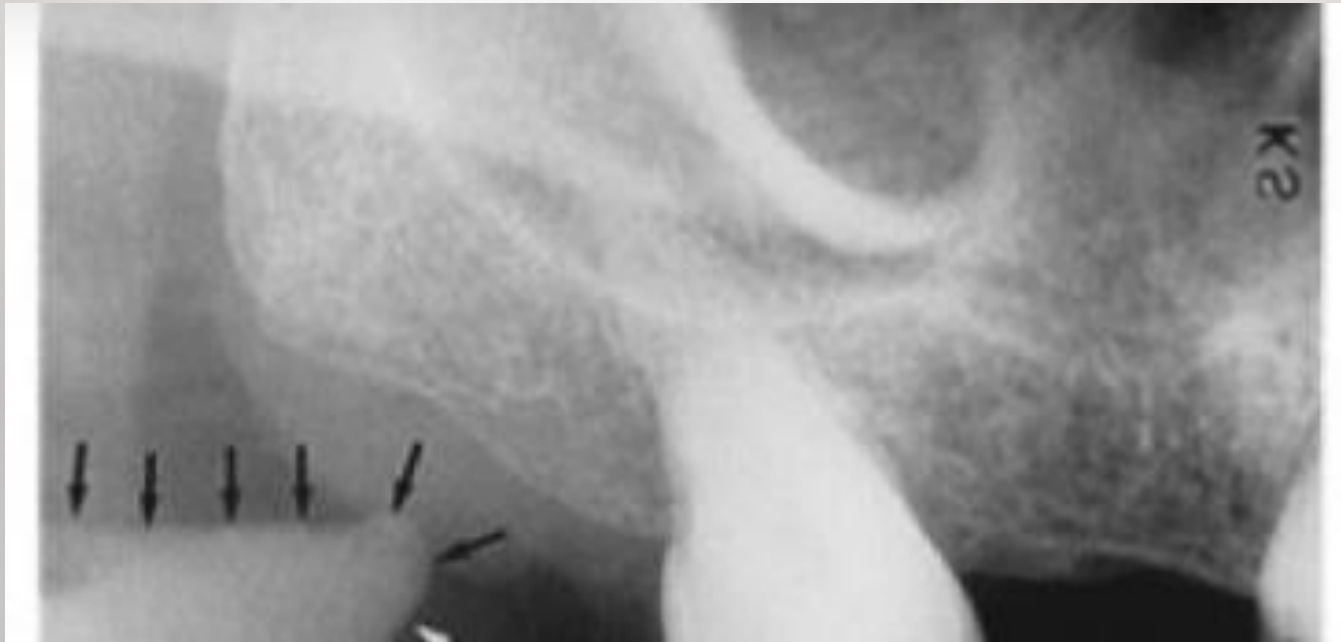

THIS IS THE
LAMINA
DURA

THIS IS THE 2ND
MANDIBULAR PREMOLAR



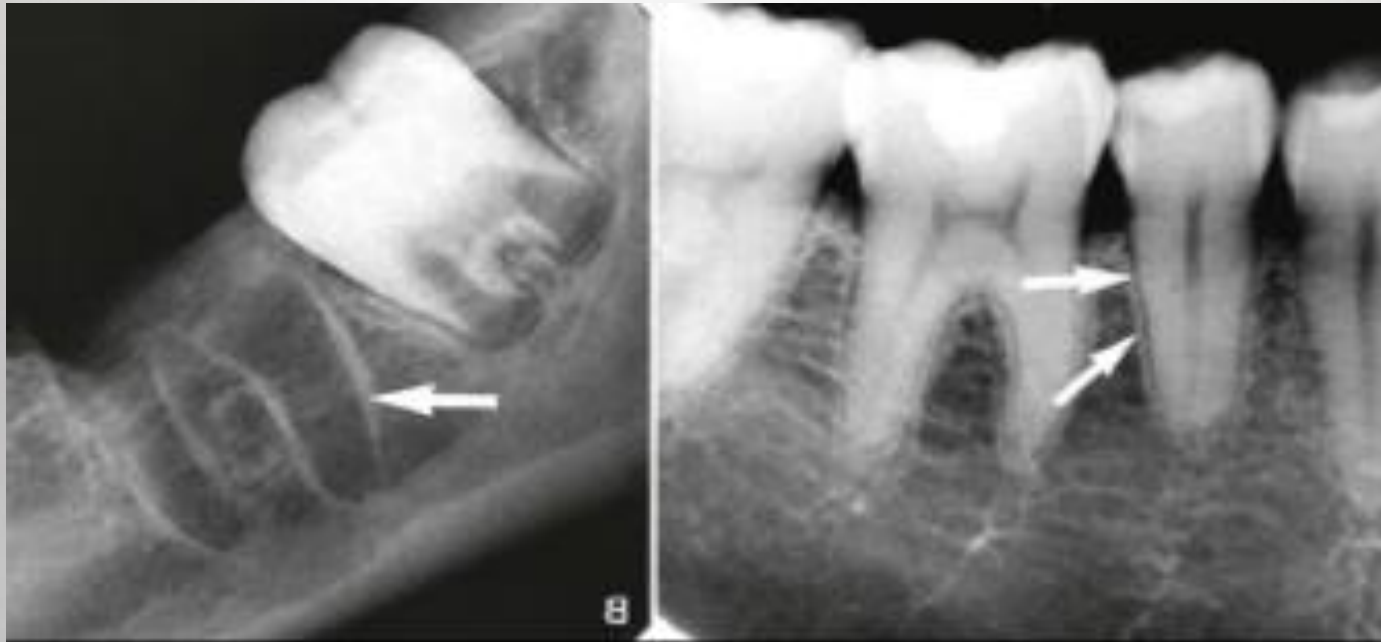

THIS IS AN IMAGE OF
THE GENIAL TUBERCLES





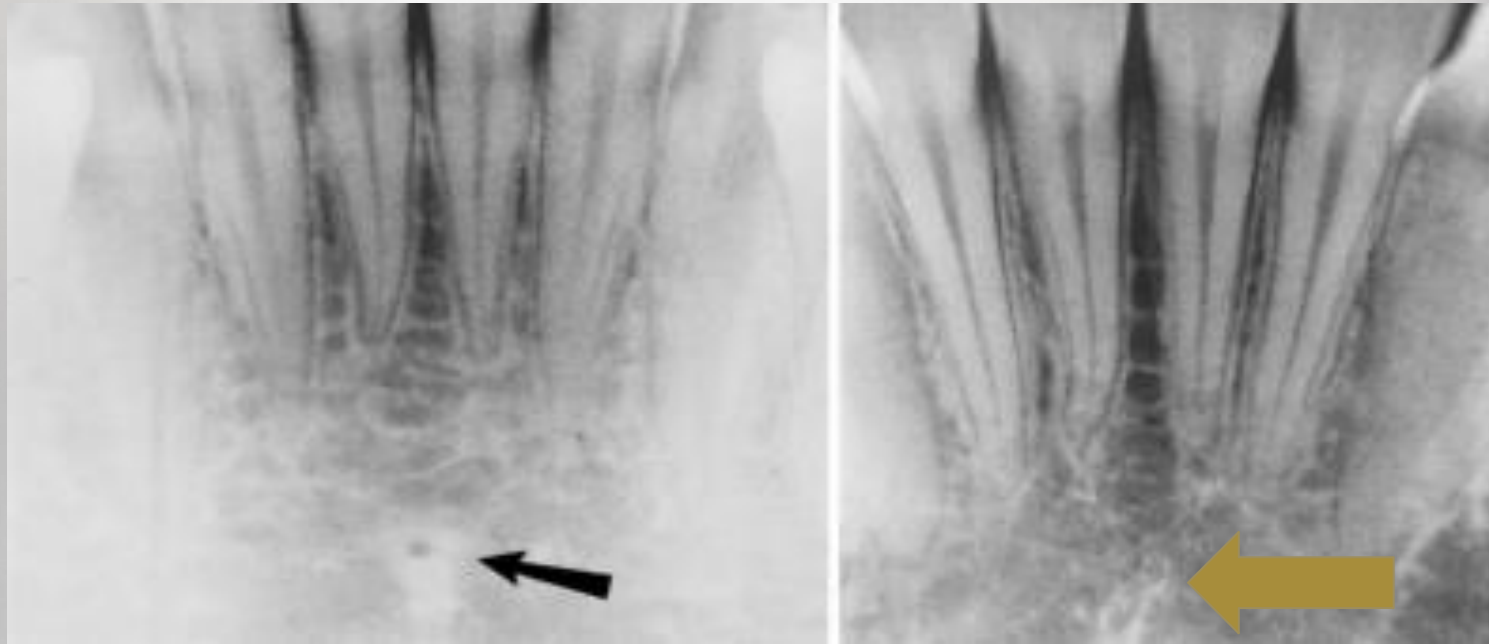

REFERENCES

❖ Drgstoothpick.com

❖ Isdent.org

❖ Joint.org

❖ Studyblue.com

❖ Pocketdentistry.com