Supernumerary
Teeth Mesioden/Mesiodente
Distodens

By Christina Valentin



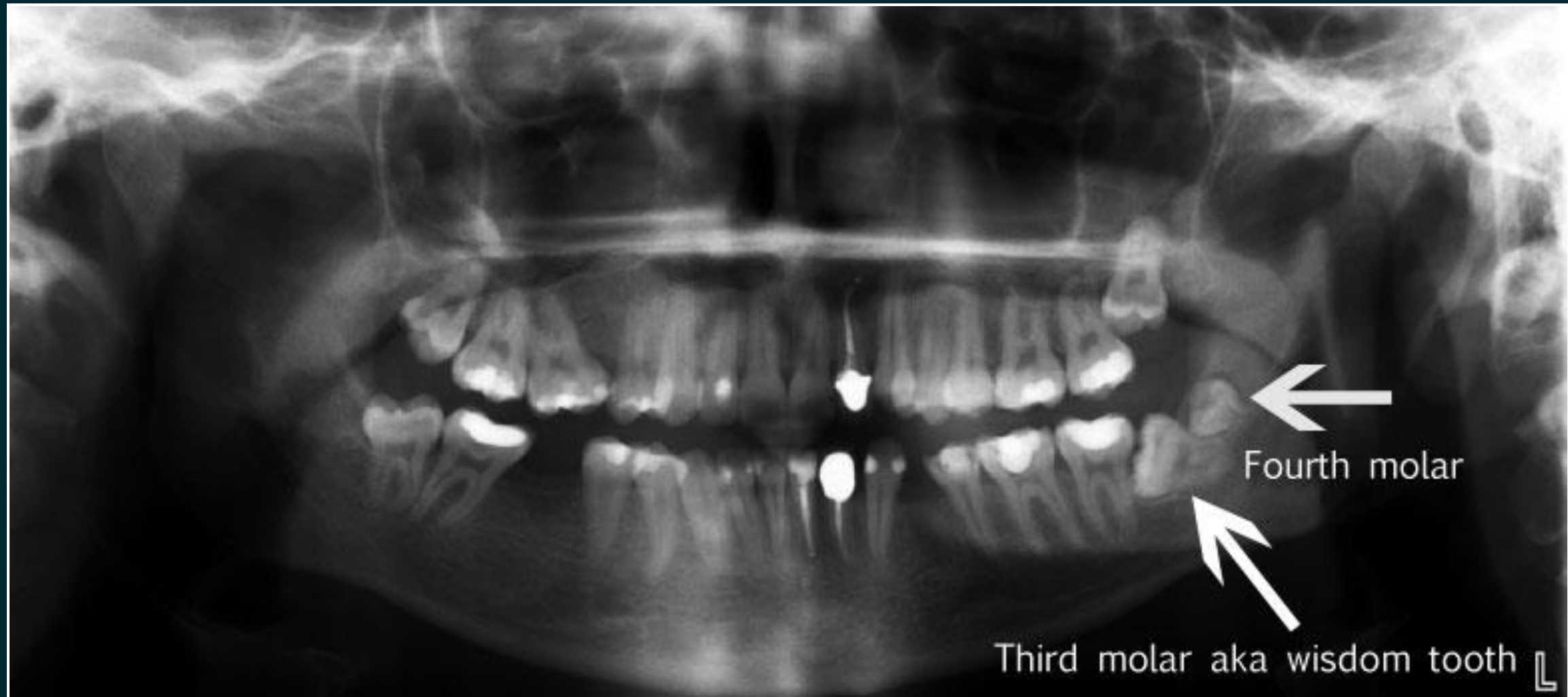

←
Fourth molar

↙
Third molar aka wisdom tooth



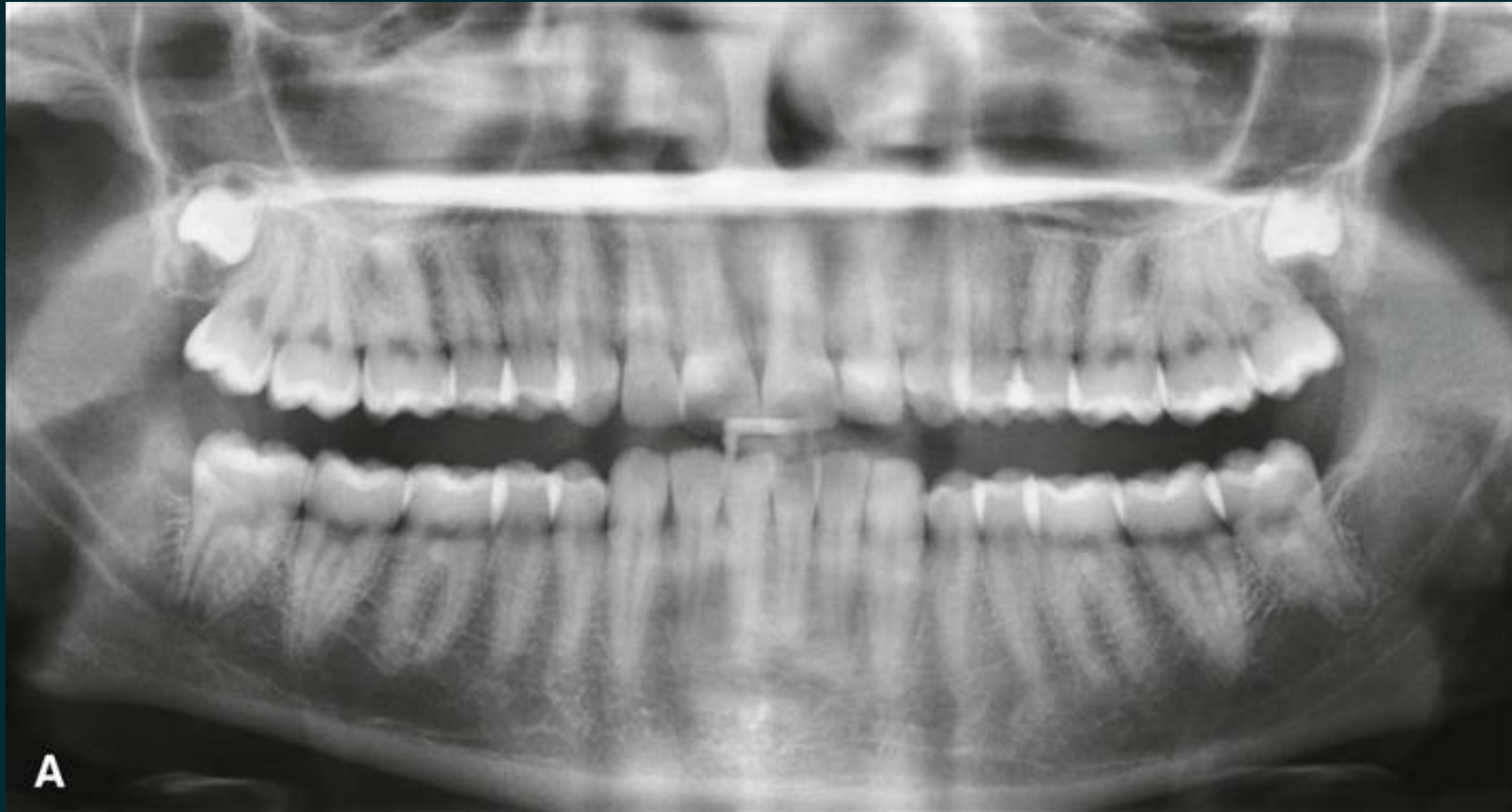

A

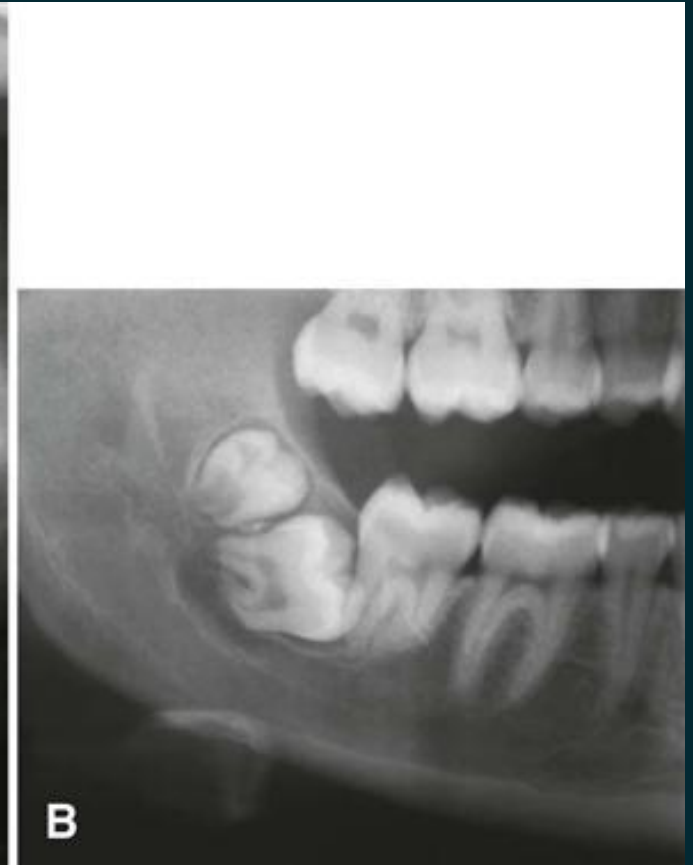

B

Distodens



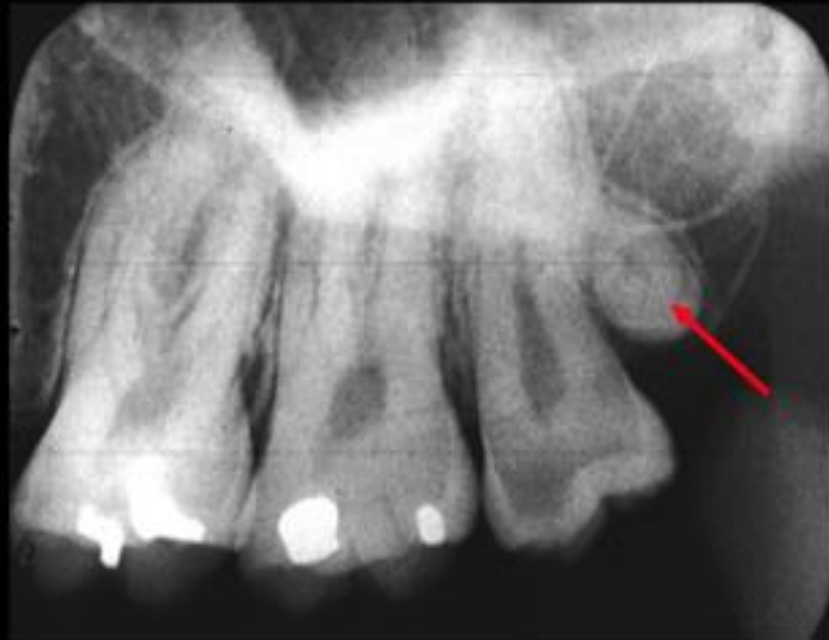

A supernumerary tooth distal to the maxillary 3rd molar



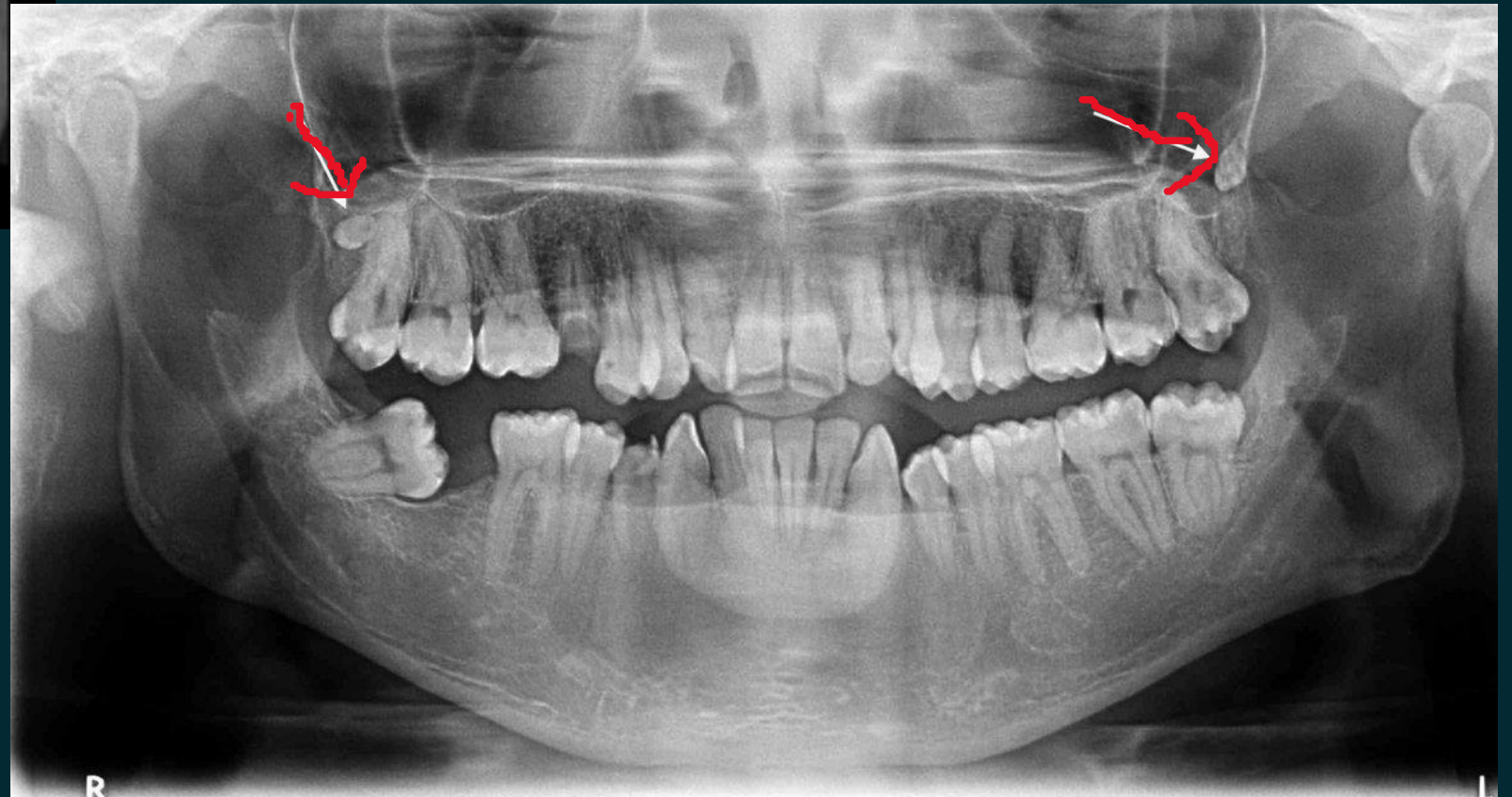

Distodens



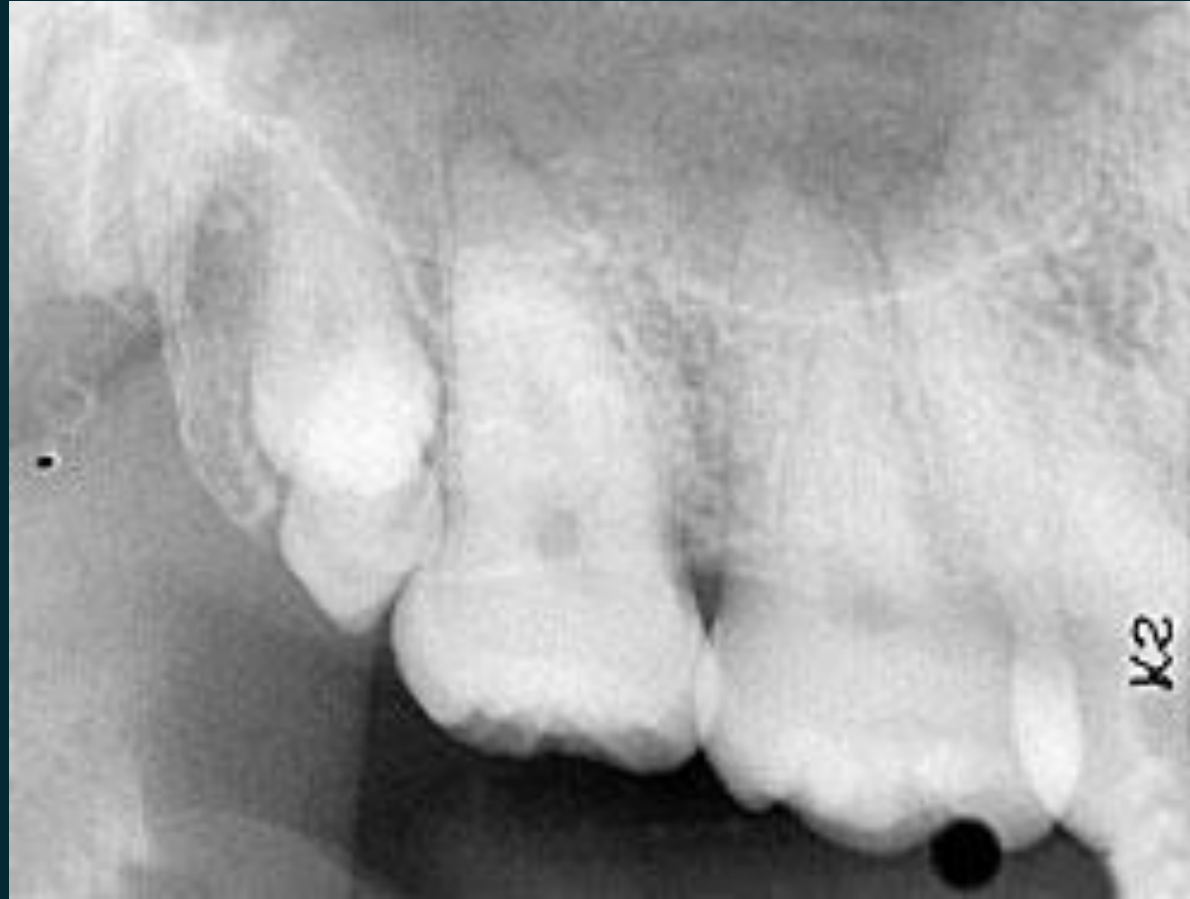

Mesiodente





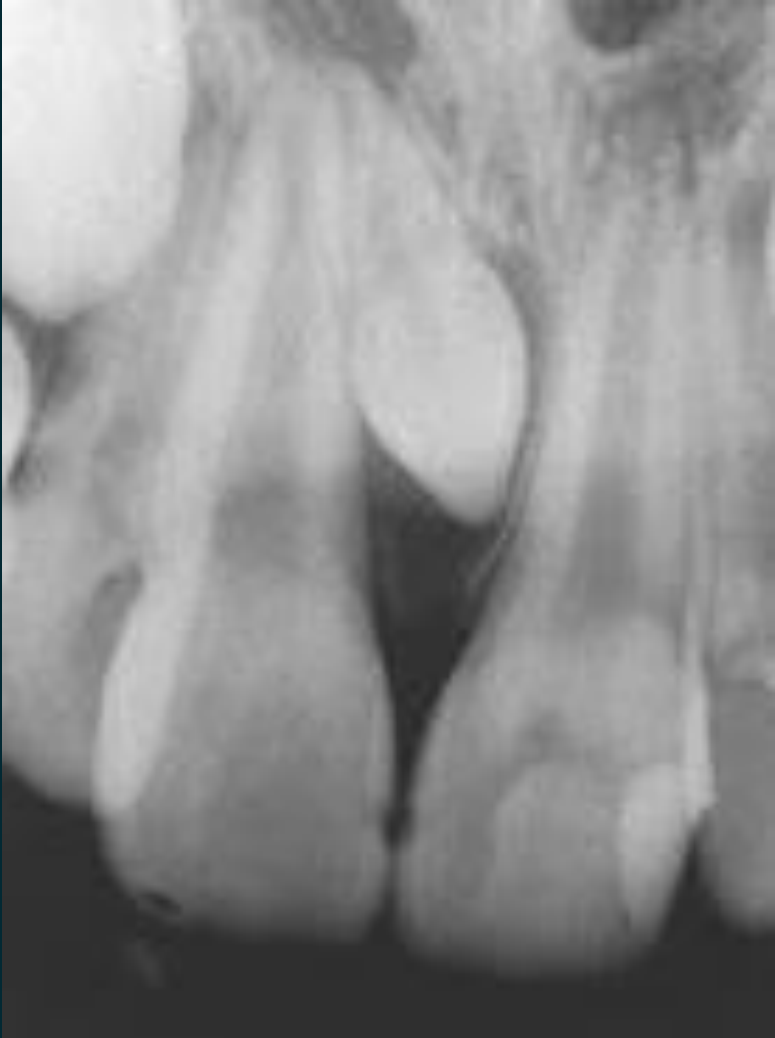

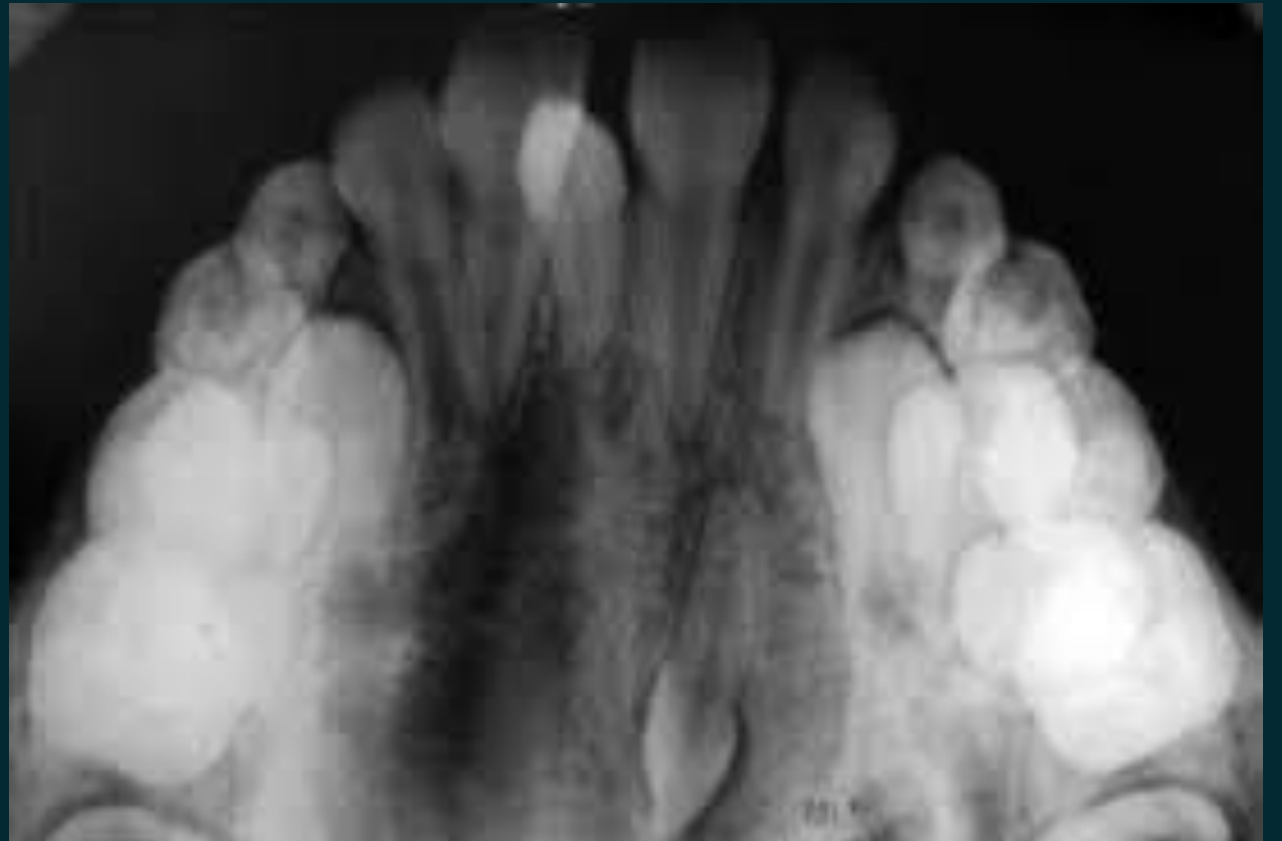

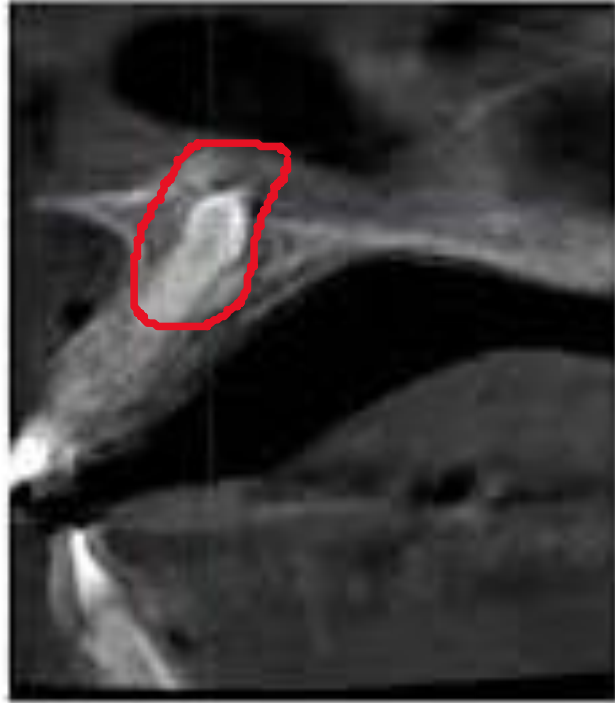

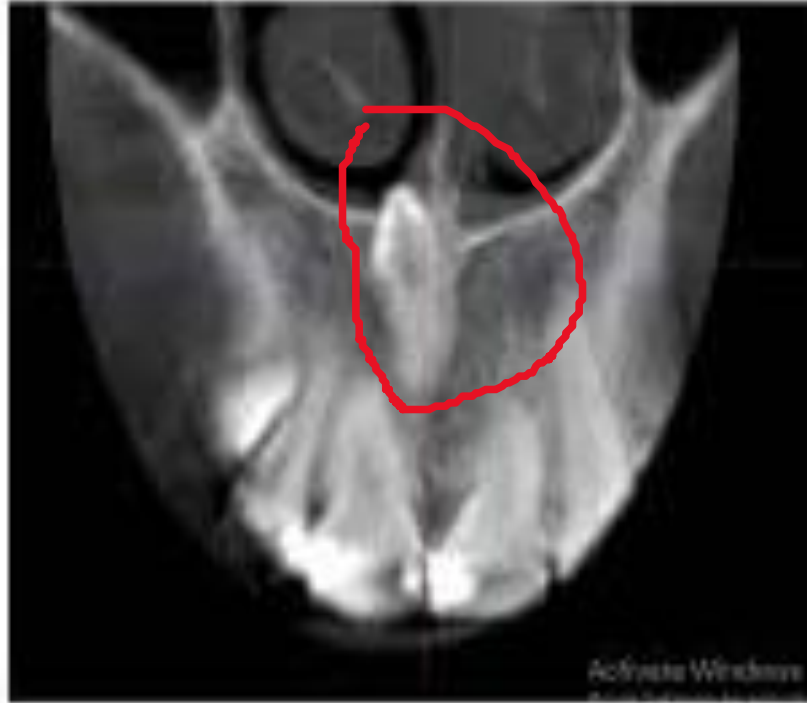

CBCT Scan Of Mesiodentite

another form of x-radiation



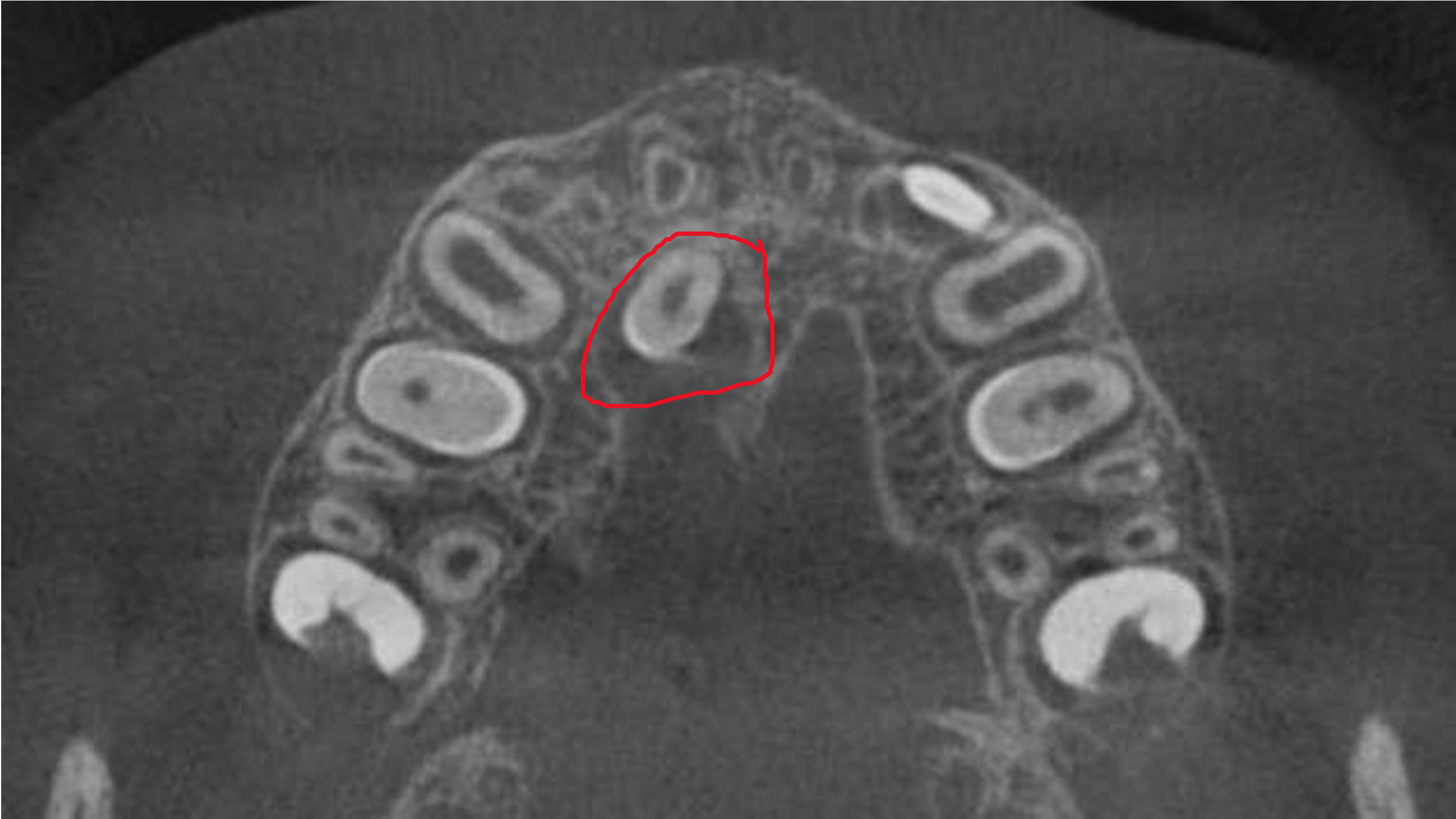

Exfoliation/ Eruption/Supernumerary Teeth

